



In the article "Indications and limits of mammoplasty with "L-scar": 30 years' experience", with number of DOI: http://dx.doi.org/10.5935/2177-1235.2018RBCP0005, published in the journal Brazilian Journal of Plastic Surgery, 2018;33(1):24-32, page 27:

Where would it seen:

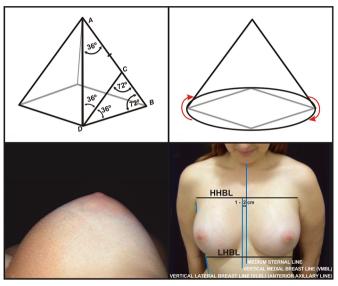

Figure 4. Vertical view of the perfect breast.

It is seen:

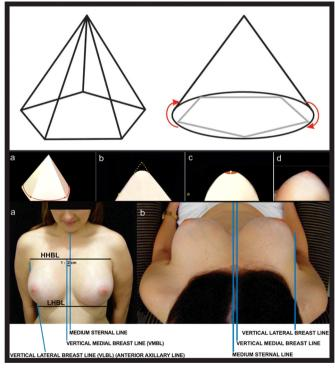

Figure 4. Vertical view of the perfect breast.